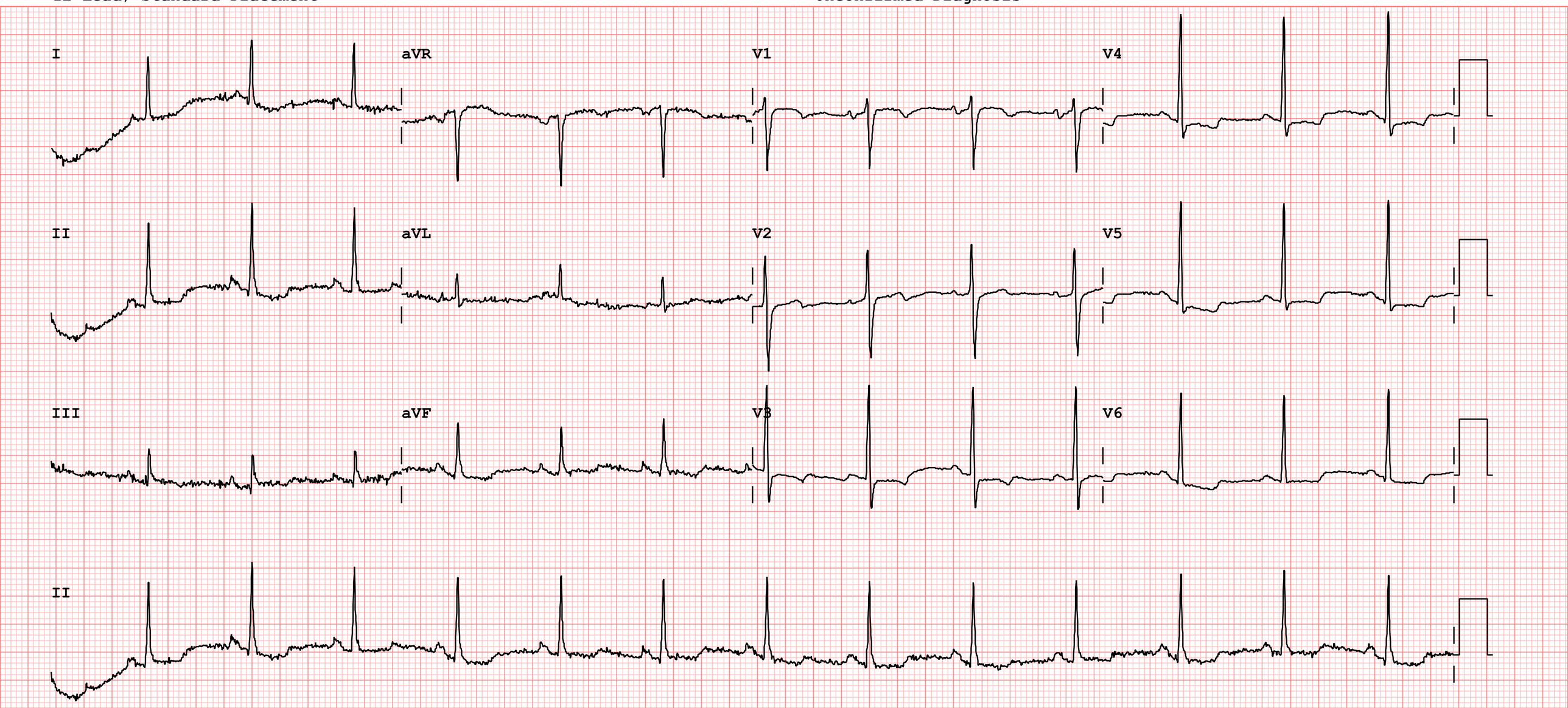
MERU KANAKALAKSHMI 02/03/2024 12:08:42

68 Years Female SRINIVASA HEART CENTRE,HNK,WGL.

Rate	81	. SINUS RHYTHM	normal P axis, V-rate 50- 99
RR	741	. PROBABLE LEFT ATRIAL ENLARGEMENT	P >50mS, <-0.10mV V1
PR	144	. BORDERLINE REPOLARIZATION ABNORMALITY	ST dep & abnormal T
QRSD	89		
QT	331		
QTcB	385		
QTcF	366		
--AXIS--			
P	43		
QRS	45		
T	216		

- BORDERLINE ECG -

12 Lead; Standard Placement Unconfirmed Diagnosis



Device: Speed: 25 mm/sec Limb: 10 mm/mV Chest: 10.0 mm/mV F 60~ 0.15-150 Hz 100B CL P?